Clinical Applications of Chemical Exchange Saturation Transfer (CEST) MRI

Kyle M. Jones, PhD, Alyssa C. Pollard, BS, and Mark D. Pagel, PhD1,2,3*



Clinical Applications of Chemical Exchange Saturation Transfer (CEST)

Mark Pagel, Kyle Jones, Alyssa Pollard

This article is accredited as a journal-based CME activity. If you wish to receive credit for this activity, please refer to the website: www.wileyhealthlearning.com/jmri

ACCREDITATION AND DESIGNATION STATEMENT

John Wiley & Sons, Inc. designates this journal based CME activity for a maximum of 1 AMA PRA Category 1 CreditTM. Physicians should only claim credit commensurate with the extent of their participation in the activity.

John Wiley & Sons, Inc. is accredited by the Accreditation Council for Continuing Medical Education to provide continuing medical education for physicians.

EDUCATIONAL OBJECTIVES

Upon completion of this educational activity, participants will be better able to:

- 1. Understand the practical issues for implementing CEST MRI acquisition and analysis methods for clinical use.
- 2. Interpret the CEST MRI results in the context of molecular and tissue

ACTIVITY DISCLOSURES

No commercial support has been accepted related to the development or publication of this activity.

Faculty Disclosures:

Editor-in-Chief: Mark E. Schweitzer, MD, has no relevant financial relationships to disclose.

CME Editor: Mustafa R. Bashir, MD, discloses research support from Siemens Healthcare and GE Healthcare.

Nicoletta Anzalone, MD, has no relevant financial relationships to disclose.

Eric Chang, MD, has no relevant financial relationships to disclose.

Bonnie Joe, MD, PhD, has no relevant financial relationships to disclose.

Tim Leiner, MD, PhD, has no relevant financial relationships to disclose. Bruno Madore, PhD, has no relevant financial relationships to disclose.

Shreyas Vasanawala, MD, PhD, discloses research support from GE Healthcare, and founder's equity in Arterys.

Authors: Mark Pagel, Kyle Jones and Alyssa Pollard have no relevant financial relationships to disclose.

This manuscript underwent peer review in line with the standards of editorial integrity and publication ethics maintained by Journal of Magnetic Resonance Imaging. The peer reviewers have no relevant financial relationships. The peer review process for Journal of Magnetic Resonance Imaging is double-blinded. As such, the identities of the reviewers are not disclosed in line with the standard accepted practices of medical journal peer review.

Conflicts of interest have been identified and resolved in accordance with the John Wiley & Sons, Inc. Policy on Activity Disclosure and Conflict of Interest.

INSTRUCTIONS ON RECEIVING CREDIT

For information on applicability and acceptance of CME credit for this activity, please consult your professional licensing board.

This activity is designed to be completed within an hour; physicians should claim only those credits that reflect the time actually spent in the activity. To successfully earn credit, participants must complete the activity during the valid credit period.

Follow these steps to earn credit:

- Log on to www.wileyhealthlearning.com/jmri
- Read the target audience, educational objectives, and activity disclosures.
- Read the article in print or online format.
- Reflect on the article.
- Access the CME Exam, and choose the best answer to each question.
- Complete the required evaluation component of the activity.

This activity will be available for CME credit for twelve months following its publication date. At that time, it will be reviewed and potentially updated and extended for an additional period.

View this article online at wileyonlinelibrary.com. DOI: 10.1002/jmri.25838

Received Feb 11, 2017, Accepted for publication May 30, 2017.

*Address reprint requests to: M.D.P., University of Arizona Cancer Center, 1515 N. Campbell Ave., Tucson, AZ 85724-5024. E-mail: mpagel@u.arizona.edu

From the ¹Department of Biomedical Engineering, University of Arizona, Tucson, Arizona, USA; ²Department of Chemistry, Rice University, Houston, Texas, USA; and ³Department of Cancer Systems Imaging, MD Anderson Cancer Center, Houston, Texas, USA

Chemical exchange saturation transfer (CEST) magnetic resonance imaging (MRI) has been developed and employed in multiple clinical imaging research centers worldwide. Selective radiofrequency (RF) saturation pulses with standard 2D and 3D MRI acquisition schemes are now routinely performed, and CEST MRI can produce semiquantitative results using magnetization transfer ratio asymmetry (MTR_{asym}) analysis while accounting for B₀ inhomogeneity. Faster clinical CEST MRI acquisition methods and more quantitative acquisition and analysis routines are under development. Endogenous biomolecules with amide, amine, and hydroxyl groups have been detected during clinical CEST MRI studies, and exogenous CEST agents have also been administered to patients. These CEST MRI tools show promise for contributing to assessments of cerebral ischemia, neurological disorders, lymphedema, osteoarthritis, muscle physiology, and solid tumors. This review summarizes the salient features of clinical CEST MRI protocols and critically evaluates the utility of CEST MRI for these clinical imaging applications.

Level of Evidence: 5 Technical Efficacy: Stage 1

J. MAGN. RESON. IMAGING 2018;47:11-27.

Agnetic resonance imaging (MRI) has profoundly changed clinical diagnoses of tissue anatomy and function, but current MRI techniques in clinical practice have had much less impact on diagnoses at a molecular level. The developing field of chemical exchange saturation transfer (CEST) MRI has potential to provide molecular information for diagnosing pathological tissues and the detection of molecular responses to treatment. This potential to provide molecular imaging has driven substantial research efforts to translate CEST MRI methods to the modern radiology clinic. This review describes the current status of clinical CEST MRI, and the current diagnostic applications that have recently been interrogated with clinical CEST MRI with an emphasis on the molecular-level information associated with each pathology.

The case for CEST MRI as a Molecular Imaging Technique

To perform CEST MRI, a radiofrequency (RF) pulse is applied at the MR frequency of a proton (the nucleus of a hydrogen atom) on an exogenous agent or endogenous biomolecule that can exchange with the protons on water molecules (Fig. 1a). The RF pulse saturates the net magnetic signal from the population of the exchangeable proton, which reduces the net signal detected by MRI. The saturated protons then exchange with water protons, resulting in a partial loss of net water signal. The RF saturation pulse is typically applied in the clinic at a low saturation power of $0.5-6 \mu T$ to improve the selectivity of saturating only the MR signal of the intended proton of a specific agent or biomolecule, hopefully without also saturating the MR signals of other protons, including water protons. In addition, the RF saturation is typically applied for a long duration of \sim 1–5 seconds to allow saturation to reach steady state. ^{3,4} During this saturation period, the exchange of protons between water and the agent or biomolecule can occur at a chemical exchange rate of ~30-1000 Hz, thereby resulting in ~30-5000 saturated protons transferred to water from each agent or biomolecule (ignoring the effects of T₁ relaxation). With sufficient saturation and chemical exchange rate, as little as ~2 mM of exchangeable protons on an

exogenous agent or endogenous biomolecule can generate a \sim 2% decrease in water signal, which can be quantitatively detected with standard MR acquisition methods (this evaluation is based on an estimate of 72% water composition in tissues; an exchange rate of 1600 Hz; saturation for 1 sec; 55.5 M concentration of H₂O molecules in pure water; and two protons per H₂O molecule). Therefore, CEST MRI has potential to provide image contrast based on specific molecular compositions at relevant millimolar physiological concentrations.

The CEST spectrum demonstrates the molecular specificity of this imaging technique, whereby exogenous agents or endogenous biomolecules can be selectively detected by their unique MR frequencies in the spectrum (a.k.a. chemical shifts measured in units of ppm; Fig. 1b). To generate a CEST spectrum at each voxel location, standard clinical CEST MRI acquisition methods repeat the selective RF saturation over a range of saturation frequencies to iteratively acquire a series of CEST-weighted images. A CEST spectrum is simply a plot of water signal amplitude of a voxel vs. saturation frequency (Fig. 1c). A CEST spectrum is also known as a Z-spectrum, because the spectrum represents the remaining net coherent magnetization immediately prior to image signal acquisition along the Z-axis.⁵ The CEST spectrum is a convenient representation because one or more CEST effects, as well as the direct saturation of bulk water at 0 ppm, can be viewed in a single graph. The semisolid molecular components in tissues cause a magnetization transfer (MT) effect that transfers saturation either through space or through similar chemical exchange of protons from the semisolid components. 6 The MT effect creates a broad baseline signal⁷ and also causes asymmetric features in the negative ppm range of the CEST spectrum (Fig. 1d).^{8–11} The MT effect must also be evaluated when quantitatively measuring CEST contrast generated from specific agents or biomolecules.

Important Considerations for a Clinical CEST MRI Protocol

Saturation Pulse

Using a multisecond saturation RF pulse or a multisecond series of pulses for clinical CEST MRI initially raised

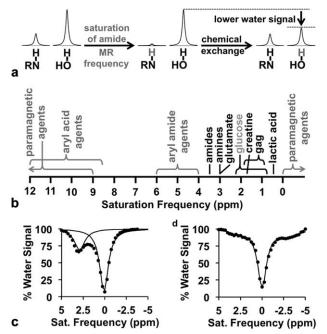

FIGURE 1: CEST MRI. a: The CEST mechanism consists of selective saturation of a labile hydrogen atom (shown in gray), and chemical exchange of this hydrogen with a hydrogen on a water molecule, which transfers the saturation to water and lowers the net coherent MR signal from water. b: Exogenous agents (gray) and endogenous biomolecules (black) are detected by applying a saturation at a specific MR frequency as listed in the chart. Many paramagnetic agents can have MR frequencies beyond the ends of the chart. c: A CEST spectrum of glutamate with 3.6 μ T saturation power applied for 5 sec shows a decrease in % water signal at 3.0 ppm. The spectrum was fit with a sum of two Lorentzian line shapes, and each Lorentzian line shape is shown on the graph. d: An endogenous CEST spectrum of a mouse with 2 μ T saturation power applied for 2 sec shows CEST from endogenous biomolecules at 1-3.5 ppm, and magnetization transfer from endogenous biomolecules at -2.5 to -4 ppm. The spectrum was fit with a sum of three Lorentzian line shapes, and the sum of the line shapes is shown as a solid line on the graph.

concerns regarding tissue heating and patient safety. However, many CEST MRI studies in human brain and torso have been safely performed with long, low-power saturation pulses, so that the safety of CEST saturation is no longer a contentious issue. The use of shaped pulses, most often Gaussian shapes, ^{12,13} adiabatic pulse shapes, ¹⁴ and other pulse shapes optimized for CEST imaging, ¹⁵ has been shown to produce almost the same saturation as a square-shaped pulse and with reduced off-resonance saturation effects, especially for protons with slower chemical exchange rates. In some cases, shorter saturation pulses have been interleaved with the MR acquisition scheme, which lowers the duty cycle of saturation power and can accommodate rapid endogenous T₂ relaxation, but at the expense of generating less saturation. ^{16,17}

To date, there has been no consensus with regard to the total saturation time or power to be used for clinical CEST MRI studies (Fig. 2). In particular, the use of less saturation power can potentially reduce the direct saturation of water when irradiating MR frequencies closer to the water frequency. Yet there has surprisingly been no correlation between saturation power or time with respect to saturation frequency among currently reported studies. Furthermore, the capabilities of the RF amplifier and transmitter coils of clinical MRI instruments can limit the selection of multisecond pulses, and can generate significant B₁ inhomogeneity (ie, spatial variability with regard to pulse power). Hardware limitations and B₁ inhomogeneity need to be addressed to ensure that a consensus of saturation parameters can eventually be employed in multiple radiology clinics.

MRI Acquisition Protocol

The acquisition of the CEST-weighted images must be rapid, before T₁ relaxation reduces the amplitude of the CEST contrast. 16 As evidence, CEST contrast can decrease after administration of a gadolinium-based T₁ contrast gent, which also shows that endogenous CEST MRI should be acquired before the application of a contrast agent. 19 Also, acquiring a series of MR images required for a CEST spectrum must be accomplished in a practical time for clinical throughput, which requires rapid imaging. Gradient echo imaging is often used for 2D image acquisitions,²⁰ although echo planar imaging²¹ and rapid acquisition with relaxation enhancement imaging²² have also been used in the clinic. Gradient echo imaging has most often been used for 3D CEST MRI.²³ Although these acquisition methods provide opportunities for many clinical studies, other methods are under development to improve acquisition speed and detection specificity.

Rapid acquisition methods are being investigated and implemented to accelerate CEST MRI. Radial²⁴ and spiral²⁵ acquisition schemes also produce rapid acquisition protocols for clinical CEST MRI that are relatively insensitive to patient motion, although these techniques are still very new and have only been reported as conference proceedings. A clever keyhole imaging method can more rapidly acquire a series of CEST-weighed images that cover a range of MR saturation frequencies.²⁶ More recently, parallel imaging and compressed sensing have been combined to accelerate acquisition times,²⁷ and MR fingerprinting²⁸ methods have been developed for fast CEST MRI protocols. The ultrafast CEST MRI method can rapidly perform CEST MRI studies, although this method requires more development for clinical use. Ultrafast CEST MRI applies a magnetic field gradient across the tissue that spatially spreads the MR frequency of the water and the CEST biomolecule or agent, and then applies frequency-selective saturation that generates a spatially encoded CEST spectrum. 29,30 This method is "ultrafast," because the entire CEST spectrum is generated with only one RF saturation pulse. However, the tissue must be homogenous across the space that is encoded by the magnetic field gradients, which has currently limited clinical applications of this technique to imaging small brain

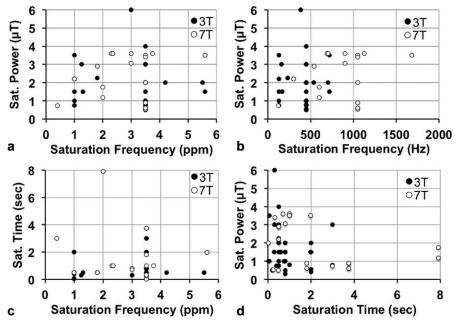

FIGURE 2: Clinical CEST MRI saturation parameters. A total of 60 published reports were surveyed that listed saturation power, time, magnetic field strength, and single saturation frequency that was analyzed. a,b: The saturation powers used in clinical CEST MRI studies have not been correlated with the investigated saturation frequencies, in units of ppm or Hz (ppm × magnetic field strength). c: The saturation times used in clinical CEST MRI studies have not been correlated with saturation frequency. d: The saturation powers and times used in clinical CEST MRI studies have not been correlated. An additional 10 studies that analyzed a range of saturation frequencies were not included in these graphs. Yet these 10 additional studies also did not show correlations between saturation parameters.

regions. As a final example, CEST MRI contrast can be rapidly generated by selectively irradiating the MR resonance of water, using on-resonance paramagnetic chemical exchange effect (OPARACHEE) MRI,³¹ quantifying exchange with saturation power on the water resonance (QUESPOWR) MRI,³² or on variable delay multiple pulse train (VDMP) MRI.³³ These methods only require the acquisition of one or two MR images because only the water frequency is irradiated, but these methods lose the specificity for detecting just one endogenous biomolecule or exogenous agent.

A variety of acquisition methods have been developed to improve the specificity of detecting CEST, or to detect CEST from specific sources. Saturation with frequency alternating RF irradiation (SAFARI) only requires the acquisition of three MR images, and a sum of these images can remove symmetrical MT effects.³⁴ A series of SAFARI acquisitions with a range of saturation powers can measure exchange rates, which may be used to more selectively detect a specific endogenous biomolecule or exogenous agent with a unique chemical exchange rate. Similarly, VDMP CEST MRI acquires two MR images with different interpulse delays, and the difference between these images detects CEST contrast only from biomolecules or agents with a specific range of chemical exchange rates.³⁵ A technique that is similar to VDMP, known as frequency labeled exchange transfer (FLEX) MRI, uses a series of interpulse delays to label exchangeable protons with their chemical shift evolution. Both VDMP and FLEX MRI have been used to

remove MT effects and direct saturation of water while detecting CEST effects in the human brain. 36,37 Chemical exchange rotation transfer (CERT) MRI³⁸ acquires two images with RF saturation that uses π and 2π radian rotation angles at one frequency, rather than using the same rotation angle for two frequencies as acquired for conventional CEST MRI. By using the same saturation frequency for both images, CERT avoids confounding contributions from B₀ inhomogeneities and asymmetric MT effects, which improves the specificity of the results. As a final example, a spin-locking RF pulse can be used rather than a saturation pulse to interrogate chemical exchange.³⁹ A spin-lock applied on the water resonance is most sensitive to intermediate chemical exchange rates, providing some specificity for detecting hydroxyl and amine protons. A spin-lock applied at a frequency other than the water frequency is most sensitive to slow chemical exchange rates, especially when the spin lock power matches the exchanging rate, which provides specificity for detecting endogenous amide protons.

CEST MRI Analysis Methods

The most simplistic analysis method requires an MR image with selective RF saturation at the MR frequency (defined as ω) of the proton on the agent or biomolecule to be interrogated, and a second MR image with RF saturation at a control frequency ($-\omega$). The magnetization transfer ratio asymmetry (MTR_{asym}) analysis method uses this simplistic approach to compare the effects of symmetric RF saturation

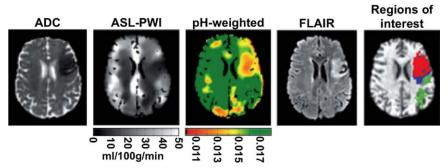

FIGURE 3: APT MRI of cerebral ischemia. A 53-year-old female patient with total anterior circulation stroke was imaged 2:48 hours after onset with diffusion-weighted MRI to obtain a map of apparent diffusion coefficient (ADC), arterial spin labeling-perfusion weighted imaging (ASL-PWI) to generate a map of cerebral blood flow, and APT MRI with saturation at 0.55 μ T for 2 sec at 3T to generate a pH-weighted map (scale in arbitrary units). The patient was imaged 34 days later with fluid attenuated inversion recovery (FLAIR) MRI, and regions of interest were identified (green = oligemia; blue = infarct growth; red = ischemic core). Adapted with permission from Ref. 57.

at frequencies ω and $-\omega$ on either side of the water resonance to determine the percent CEST signal. However, the CEST spectrum is inherently asymmetric (Fig. 1d), so that MTR_{asym} measurements are inaccurate (yet as shown in examples below, even semiquantitative MTR_{asym} analyses can be used for clinical diagnoses). Furthermore, the B₀ inhomogeneity of the static magnetic field causes the entire CEST spectrum to shift by different amounts at each voxel location, which compromises the symmetry-dependent MTR_{asym} analysis method. For these reasons, B₀ mapping methods must be incorporated with CEST MRI acquisitions that measure MTR_{asym}, which lengthens total scan times. However, the CEST as the context of the components of the co

Alternatively, a series of many RF frequencies can be iteratively saturated to generate a full CEST spectrum. Methods to optimize the list of RF saturation frequencies have been developed, which can reduce clinical acquisition times. 43 The acquisition of a full CEST spectrum provides opportunities for more accurate analysis methods. For example, a series of analytical methods can account for "RF spillover," or unintended direct saturation of the water when the MR frequency of the proton on the agent or biomolecule is close to the MR frequency of water. 40,44 An analysis method that accounts for apparent exchange-dependent relaxation (AREX) can remove the background MT effect when analyzing CEST spectra, while also using a T₁ relaxation map to correct for the effects of T₁ relaxation on CEST amplitudes, to measure a pure APT signal amplitude. 45 The CEST signals, MT, and direct saturation of water in a full CEST spectrum can be simultaneously analyzed with the Bloch equations modified for chemical exchange (also known as the Bloch-McConnell equations). 7,46 This fitting method requires extensive computation time and substantial expertise with a matrix exponential in inhomogenous form⁴⁷ or homogenous form, 48 or by calculating the eigenvalue of the matrix corresponding to slow water signal decay. 49 Alternatively, spectral features in the CEST spectrum can be fit with Lorentzian line shapes, which works best when

analyzing the CEST spectrum acquired at low saturation power and with samples or tissues that have long T_2 relaxation times. Finally, these analysis methods may need to account for significant temporal drift in a B_0 and B_1 field caused by the heating of gradient amplifiers or samples, especially when acquisition methods with high saturation powers or high duty cycles are used. 52,53

Amide Proton Transfer

Amide protons typically have a chemical exchange rate of $\sim 30~Hz$. 54 Although the amides of semisolid proteins have a broad range of MR frequencies and short T_1 and T_2 relaxation time constants that can generate MT effects, mobile proteins and peptides have longer relaxation times and have amide groups that exhibit a more narrow range of MR frequencies centered at $\sim 3.5~ppm$. The concentration of amide groups in endogenous mobile peptides and proteins is $\sim 5-8~mM$ in most tissues. 54,55 These three conditions are appropriate for detection of amide protons with CEST MRI. This important source of CEST MRI contrast is often described as amide proton transfer (APT) MRI.

APT MRI of Cerebrovascular Stroke

APT MRI has shown excellent success in identifying ischemic regions of brain tissue in patients who have suffered a cerebrovascular stroke. Decreased cerebral blood flow during a stroke causes an increase in ATP hydrolysis and reduced bicarbonate buffering, which causes the intracellular pH to decrease. This decreased pH causes a decrease in the exchange rate of amide protons, because the chemical exchange of amides in proteins is base-catalyzed. This decrease in the exchange rates of amide protons causes ischemic tissue to have decreased APT MRI contrast, which can be detected even with a relatively low 0.5 μ T saturation power (Fig. 3). The ischemic core can show a significant decrease in APT compared to the hypoperfused region surrounding the infarcted tissue that ultimately survives. Furthermore, studies with rat models (that have yet to be

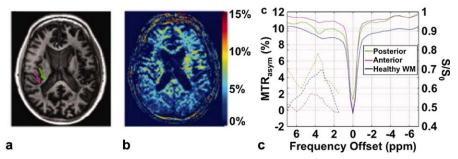

FIGURE 4: APT MRI of multiple sclerosis. a: A T_1 -weighted MR image identified the heterogeneous periventricular lesion with an anterior hypointense region (green arrow) and a posterior hyperintense region (magenta arrow). b: The MTR_{asym} map with saturation at 3.5 μ T for 1 sec at 7T magnetic field strength showed that the lesion had increased MTR_{asym}. c: CEST spectra (right y-axis) and MTR_{asym} (left y-axis) showed strongest CEST signal in the posterior region. Adapted with permission from Ref. 60.

translated to the clinic) indicate that hemorrhagic vs. ischemic stroke can be distinguished by hyperintense vs. hypointense APT MRI contrast.⁵⁹ This strong evidence attests that APT MRI may benefit an MRI stroke protocol at 3T magnetic field strength to provide diagnostic imaging information that complements anatomical MRI, arterial spin labeled imaging, and perfusion- and diffusion-weighted imaging.

APT MRI of Neurological Disorders

The biochemical neuropathology of multiple sclerosis (MS) in the brain and spinal cord includes the accumulation of mobile proteins in normal-appearing white matter. This protein accumulation increases the APT MRI contrast, which can be detected at 7T and a moderate 2-3.5 μ T saturation power (Fig. 4).60 In addition, analysis of the CEST spectrum shows increased asymmetry around the amide CEST peak in lesions and normal-appearing white matter in the spine of MS patients compared to healthy white matter in healthy subjects. 61 More recently, APT MRI has been suggested as a method to detect reduced mobile protein content related to Alzheimer's disease, but this use of APT MRI has not yet been translated to clinical studies. 62 Importantly, the NOE at approximately -3.5 ppm can also change as a consequence of a neurological disorder, causing MTR_{a-} sym analysis to change even if the APT signal at +3.5 ppm does not change. For this reason, more sophisticated analysis

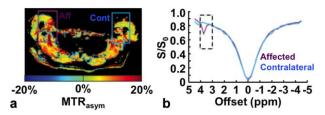

FIGURE 5: APT MRI of lymphedema. a: A spatial map and b: CEST spectra of MTR_{asym} with saturation at 1 μ T for 75 msec at 3T magnetic field strength shows stronger CEST in the affected lymphedematous arm (Aff) than the contralateral arm (Cont) of a 42-year-old female patient previously treated for breast cancer with tamoxiphen chemotherapy. Adapted with permission from Ref. 63.

methods described above may be required to improve the diagnostic value of CEST MRI for these pathologies.

APT MRI of Lymphedema

Lymphedema is swelling caused by the accumulation of protein-rich lymph fluid in the interstitium when the lymphatic load exceeds the lymphatic transport capacity. In particular, breast cancer treatment-related lymphedema (BCRL) is one of the most frequent complications among patients with breast cancer. This elevated interstitial protein accumulation can be detected in the affected arms of BCRL patients with APT MRI relative to the contralateral arm, while no significant difference between arms of healthy volunteers was detected with APT MRI (Fig. 5). 63 This study was performed with 1.0 μ T saturation power and 3T magnetic field, which facilitates dissemination of this technique for studying BCRL and other types of lymphedema.

APT MRI of Solid Tumors

APT MRI has been used empirically to analyze solid tumors, although the interpretation of the imaging contrast is still under study. Strong evidence indicates that the concentrations of mobile proteins and peptides are higher in tumors,⁵⁵ which generate higher APT MRI contrast.^{64,65} Metabolically active tumors produce excess lactic acid in the extracellular tumor microenvironment as a consequence of enhanced aerobic glycolysis, known as the Warburg effect.⁶⁶ This decrease in tumor pH should generate lower APT MRI contrast due to slower exchange rates from amide groups because the chemical exchange of protons from amides to water is base-catalyzed. These two counteracting conditions can cause the APT MRI contrast from tumors to be only slightly higher or unchanged relative to normal tissues, especially for low-grade tumors (Fig 6a).⁶⁷ Furthermore, the MTR_{asym} analysis of CEST at +3.5 ppm relies on the control MR signal with saturation at -3.5 ppm. Yet tumors have a reduced background MT effect with saturation at -3.5 ppm, which creates a poor control MR signal and causes the APT contrast at +3.5 ppm measured by MTR_{asym} to appear artificially high (see CEST MRI

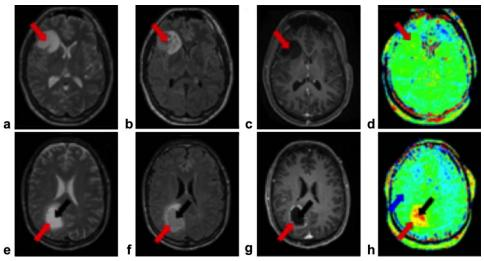

FIGURE 6: APT MRI of cancer. a–d: A 30-year-old female patient with low-grade oligodendroglioma and e–h: a 58-year-old male patient with high-grade glioblastoma were scanned. a,e: T₂-weighted images and b,f: fluid attenuated inversion recovery images that showed the locations of the tumor rim (red arrow) and core (black arrow). c,g: Gadolinium-enhanced T₁-weighted images showed no contrast enhancement for the low-grade tumor, and an enhancing rim with a nonenhancing central area for the high-grade tumor. d,h: APT-weighted images showed isointensity compared with contralateral brain tissue for the low-grade tumor, and hyperintensity compared to normal brain tissue (blue arrow) for the high-grade tumor. Adapted with permission from Ref. 73.

Analysis Methods, above, for details about MTR_{asym} analysis). The background MT effect at +3.5 ppm can also complicate the analysis of the pure APT contrast at this MR frequency. 68

Despite these complications, clinical APT MRI at 3T and 7T magnetic field strengths has shown promising empirical utility to improve assessments of tumors in the breast and brain (Fig. 6b). 23,69-72 APT MRI contrast has shown a positive correlation with tumor grade as assessed with histopathology.^{73–75} Treatment has been shown to reduce APT MRI contrast. 76,77 Correspondingly, APT MRI generated lower contrast in pseudoprogression from posttreatment inflammation compared to recurrent glioma.⁷⁸ High APT MRI contrast has been more correlated with high-grade gliomas than strongly enhancing imaging regions with gadolinium-based MRI contrast agents. Higher saturation powers have produced stronger CEST contrast in these studies, among the wide range of 0.5-4.0 μ T saturation powers tested (Fig. 2). Notably, amide protons have a slow ~30 Hz chemical exchange rate that should produce maximum CEST contrast at $\sim 1.0 \mu T$ saturation power. Therefore, stronger CEST contrast produced with saturation powers much greater than 1.0 μ T may be due to effects other than APT from amide protons. This issue exemplifies how CEST MRI can be complicated to interpret.

Future clinical studies of tumor imaging with APT MRI should take care to avoid misinterpreting cystic, necrotic, or hemorrhagic areas as viable tumor in APT MR images, because tumor necrosis and hemorrhage can also have higher mobile protein concentrations. The and Telegisted MRI scans are typically acquired before CEST scans to delineate these regions. Additionally, the Telegisted MRI scans are typically acquired before CEST scans to delineate these regions.

relaxation time constant of gray matter is $\sim 60\%$ longer than for white matter, which allows a stronger CEST effect to be generated in gray matter that can be misinterpreted as a stronger ATP MRI contrast associated with brain tumors. So Therefore, normal gray and white matter should be mapped in future clinical APT MRI studies that analyze brain tumors. Similar T_1 relaxation maps should be incorporated into APT MRI analyses of other tumor types as well. Alternatively, CEST analysis methods that compensate for T_1 relaxation should be used to improve CEST quantification, such as CESTR* analysis with T_1 and T_2 compensation. The stronger of the strong

Amine CEST MRI of Solid Tumors

Similar to APT MRI arising from endogenous amide protons, the amine protons of endogenous mobile proteins, peptides, and amino acids can generate clinical CEST MRI contrast with selective saturation at 3.0 ppm, even at 3T magnetic field strength.⁸¹ As with amide protons, the chemical exchange of amine protons with water is base-catalyzed. Importantly, the rate of chemical exchange of amine protons with water is faster than with amide protons and can be too fast to generate CEST at high pH greater than 7.0. Therefore, an acidic tumor microenvironment less than pH 7.0 slows the chemical exchange of amide protons, causing an increase in CEST contrast. This pH dependence works synergistically with the higher concentration of mobile proteins and peptides in tumors, causing amine CEST MRI contrast to be higher in acidic tumors (Fig. 7). In addition, the faster chemical exchange rate of amine protons relative to amide protons has potential to generate stronger overall CEST MRI contrast, and can be generated with a shorter

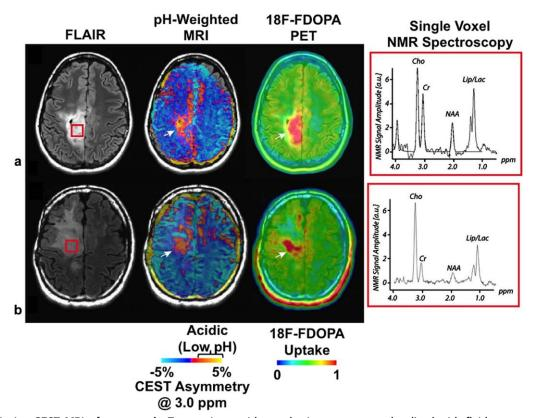

FIGURE 7: Amine CEST MRI of cancer. a,b: Two patients with anaplastic astrocytomas localized with fluid attenuated inversion recovery (FLAIR) imaging (left) showed CEST asymmetry at 3.0 ppm, which was interpreted to arise from low pH areas (center). These regions of low pH matched ¹⁸F-FDOPA uptake measured with positron emission tomography (right); and c: Lactate measured from NMR spectroscopy taken from the brain area shown in the red box in the anatomical FLAIR images. Cho = choline; Cr = creatine; NAA = N-acetyl aspartate; Lip/Lac = mobile lipids and/or lactate. Adapted with permission from Ref. 81.

saturation pulse that can shorten the total acquisition time. The faster chemical exchange rate of amines requires a high 6 μ T saturation power to generate good CEST contrast. A clever combination of APT MRI and amine CEST MRI compares the ratio of CEST contrasts at 3.5 and 2.75 ppm to exploit the opposite pH dependencies of CEST signal amplitudes on the chemical exchange rates of amide and amine protons, known as amine/amide concentrationindependent detection (AACID).82 This combination method has shown promise for detecting changes in response to antitumor treatment, but has not yet been translated to the clinic.83 The same concerns regarding the interpretation of APT MRI should be applied to amine CEST MRI and AACID MRI, including consideration for cystic, necrotic, or hemorrhagic areas and the effects of relaxation times, which may lead to lower-than-anticipated differences in CEST contrast in tumor vs. normal tissues in clinical amine CEST maps.⁸⁴ Furthermore, the CEST spectra of amides and amines have moderately broad CEST peaks. Saturation at 3.5 ppm may generate some CEST from amines and saturation at 3.0 or 2.75 ppm may generate some CEST from amides. This potential to saturate multiple types of protons should be considered when interpreting endogenous CEST MRI results. Newer acquisition methods

that improve the specificity of only detecting amides or amines may improve these types of endogenous CEST MRI studies.

GagCEST MRI of Osteoarthritis

Glycosaminoglycans (GAGs) serve an important role in cartilage of the knee and intervertebral discs, and the loss of GAG is an early indicator of osteoarthritis in the knee and spine.⁸⁵ GAGs have amide protons with an MR frequency of 3.2 ppm and hydroxyl protons with MR frequencies ranging from 0.9-1.9 ppm (detection ranges between 0 and 2.0 ppm have also been reported). Although both types of exchangeable protons generate CEST contrast, the hydroxyl protons have a faster average chemical exchange rate (>1000 Hz vs. 10-30 Hz) and higher concentration (350-400 mM vs. 100-125 mM) than the amide protons in vivo. 86,87 Therefore, gagCEST MRI focuses on the greater CEST contrast generated from the hydroxyl protons of GAGs. GagCEST MRI studies show better performance at 7T magnetic field strength due to the close proximities of the MR frequencies of the hydroxyl protons and water,⁸⁸ although many recent studies at 3T magnetic fields have also been performed. A wide range of saturation powers of

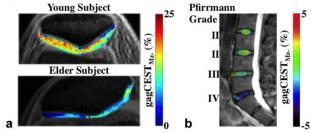

FIGURE 8: GagCEST MRI of knee and spine. a: Maps of patellar cartilage in a young volunteer and an elderly 65-year-old male patient with knee pain showed differences in gagCEST signal, after applying 2.2 μT saturation for 0.5 sec at 7T magnetic field strength. b: GagCEST signal at 0.5–1.5 ppm was measured with 0.8 μT saturation power applied for 1 sec at 3T magnetic field strength, which was overlaid on a sagittal T_2 -weighted MR image of lumbar intervertebral disks of a 41-year-old male patient. Decreased gagCEST contrast was observed with increasing Pfirrmann grade that scores intervertebral disk degeneration. Adapted with permission from Refs. 97 and 99.

0.5–3.5 μ T have been tested, and consensus regarding the best saturation power has yet to be reached.

GagCEST MRI has shown promise for diagnosing osteoarthritis in the knee (Fig. 8a). Low MTR_{asym} values suggest low GAG concentrations in the patellar facet and the femoral trochlea in patients with high knee pain scores, ⁸⁹ in the trochlear groove and tibial cartilage of normal volunteers, ¹⁴ and in surgically repaired cartilage. ⁹⁰ GagCEST MTR_{asym} values showed a greater correlation with pain scores than quantitative measurements made with conventional MR images. ⁹¹ To confirm these results, gagC-EST MRI has shown diagnostic performance that was similar to delayed gadolinium enhanced MRI contrast (dGEMRIC), T₂-weighted MRI, and ²³Na MRI. ^{90,92}

GagCEST MRI has also shown promise for analyzing the GAG composition of intervertebral disks (Fig. 8b). Lower MTR_{asym} values from gagCEST studies showed a moderate correlation with the severity of lumbar degenerative disc disease. ^{92–94} GagCEST MRI contrast was significantly lower in patients with spondyloarthritis ⁹⁵ and facet tropism, ⁹⁶ and was correlated with the degree of reported back pain. ⁹⁷ However, gagCEST MRI contrast may also decrease with age, regardless of symptoms, ^{98,99} suggesting that additional studies are needed to assess the specificity of gagCEST MRI for all patients.

GluCEST MRI of Neurological Disorders

A great number of metabolites have exchangeable protons that can generate a CEST effect. Selectively detecting only a single metabolite amidst the great number of metabolites within tissues is daunting due to the strong overlap of the MR frequencies of these metabolites. Glutamate (glu) is a remarkable exception that shows a CEST peak at 3.0 ppm through chemical exchange from the amine group. As

another advantage, glutamate is often present at higher concentrations than other metabolites in the brain, which facilitates the CEST detection of glutamate. The imaging of glutamate with CEST MRI, known as gluCEST MRI, has been successfully performed in healthy brain tissue and the spinal cord. $^{100-103}$ A 3.6 μT saturation power is used to generate strong CEST contrast, and this relatively high saturation power is reasonable considering the separation of the MR frequencies of glutamate and water, and the fast exchange rate of the labile protons on glutamate. As a limitation, clinical gluCEST MRI studies have only been performed at 7T magnetic field strength, which offers more selective saturation of glutamate than at 3T.

GluCEST MRI has shown strong potential for improving clinical diagnoses. First, to validate that gluCEST MRI is specific for glutamate, MTR_{asym} analysis showed that the glutamate distribution between gray and white matter was similar to positron emission tomography (PET) maps that used a radionuclide agent that targeted the glutamate receptor. 101 Additionally, the gluCEST ratio from gray and white matter is strongly correlated with the ratio of glutamate concentration measured with ¹H MR spectroscopy. 100,101 A gluCEST MRI brain study correctly lateralized the temporal lobe seizure focus in patients with epilepsy, which was corroborated with MR spectroscopy (Fig. 9). 102 Relative glutamate concentrations in the spinal cord may serve as an additional biomarker for multiple sclerosis, which may complement the mobile protein content measurements made with APT MRI. 103

CrCEST MRI and Latest MRI of Muscle Physiology

The specificity of metabolite detection can be improved by changing a metabolite's concentration while other metabolite concentrations are unchanged, and then obtaining the difference in CEST MRI results before and after the change in concentration. This strategy has been successfully employed to detect a change in creatine 104-106 and lactate 107 concentrations in human leg muscle before and after 2-3 minutes of mild-to-moderate exercise (Fig. 10). Importantly, these CEST MRI results are not affected by increased blood perfusion in muscle after exercise. 108 Validation with MR spectroscopy at lower spatial resolution showed that CEST MRI was correlated with changes in concentration for each metabolite. In addition, an increase in lactate concentration can be detected in solid tumors after intravenously administered pyruvate is metabolized to lactate due to enhanced aerobic glycolysis in cancer cells, although this technique has not yet been translated to the clinic. 107

Creatine CEST (CrCEST) MRI detects a change in the CEST effect at 1.8 ppm from the guanidinium group of creatine, while lactate CEST (LATEST) MRI detects a change in CEST at 0.4 ppm from the hydroxyl group of

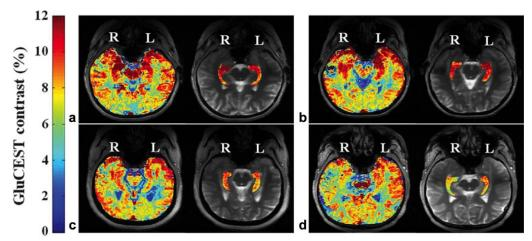

FIGURE 9: GluCEST MRI of temporal lobe epilepsy (TLE). Two epilepsy patients with a,b: nonlesional right TLE showed a visible increase in the GluCEST signal in the right hippocampus, while c,d: two patients with nonlesional left TLE showed increased GluCEST signal in the left hippocampus. Images were acquired from a: a 40-year-old female patient; b: a 47-year-old female patient; c: a 25-year-old female patient; d: and a 47-year-old male patient, with 3.06 μ T saturation power applied for 0.8 sec at 7T magnetic field strength. Adapted with permission from Ref. 102.

lactate. ¹⁰⁷ As an example of the importance of optimizing an MRI protocol to detect a specific biomarker, clinical CrCEST MRI has been performed at 3T and 7T magnetic strengths, while clinical LATEST MRI after exercise has only been demonstrated at 7T due to the close proximity of

the MR frequencies of lactate and water. Also, CrCEST MRI has been performed with higher 1.75–2.9 μ T saturation power to accommodate the fast chemical exchange rate of creatine's guanidinium group, while LATEST MRI was performed with lower 0.73–1.17 μ T saturation power, again

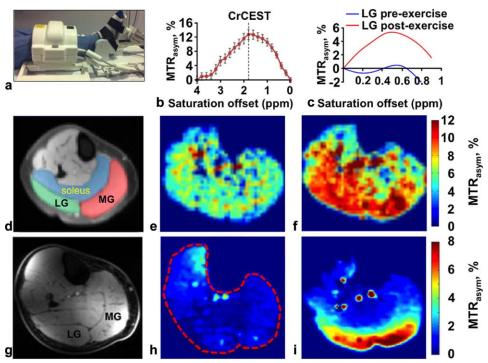

FIGURE 10: CrCEST and LATEST MRI of muscle metabolism. a: A volunteer used a foot pedal in the magnet for mild plantar flexion exercise, and the lower leg was imaged with a 28-channel knee coil. MTR_{asym} plots of b: crCEST after exercise, and c: LATEST in the later gastrocnemius muscle before and after exercise, showed strong CEST signals at 1.9 ppm and 0.5 ppm, respectively. d,g: Anatomical images of human calf muscle showed the locations of the soleus, medial gastrocnemius (MG) and lateral gastrocnemius (LG). e,h: MTR_{asym} maps before and f,i: after exercise show a signal increase the MG and LG muscles that indicated accumulation of e,f: creatine and h,i: lactic acid. CrCEST images were acquired with saturation applied at 2.9 μ T power for 1 sec, and LATEST images were acquired with 0.73 μ T power for 3 sec. Both image sets were corrected for corrected for B₀ and B₁ inhomogeneities. CrCEST and LATEST studies were performed at 3T and 7T magnetic field strengths, respectively. Adapted with permission from Refs. 104, 105, and 107.

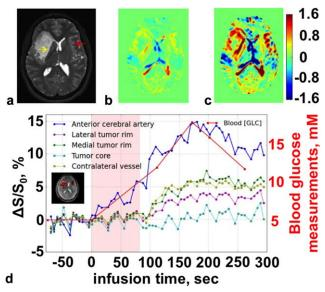

FIGURE 11: GlucoCEST MRI of cancer. a: An anatomical T_2 -weighted MR image showed the location of the tumor (yellow arrow). b: The increase in CEST signal after saturation was applied at 1.96 μ T power for 2.4 sec at 1.2 ppm between 0 and 110 sec after starting the infusion, and c: between 110 and 295 sec after starting the infusion, showed the glucose accumulation in the tumor rim. d: The dynamic changes in MTR_{asym} signal showed the rate of glucose uptake in various tumor regions. Adapted with permission from Ref. 115.

due to the proximities of the MR frequencies of lactate and water. Despite the use of low saturation powers, the CrCEST and LATEST CEST spectra have broad, overlapping CEST signals, raising a concern that CrCEST may be affected by lactate and LATEST may be influenced by creatine, potentially compromising the specificity of each CEST technique. This issue of specificity is a common issue among many CEST MRI methods that are designed to detect a single endogenous metabolite, which must be considered when interpreting the results from clinical studies or when selecting an acquisition method that may have improved specificity.

Exogenous CEST Agents

Similar to CrCEST and LATEST MRI, the use of an exogenous CEST agent has the powerful advantage of acquiring CEST MRI images before and after administration of the agent, so that the difference between the images can isolate the CEST effect from the agent (assuming that all other CEST sources are static). However, potential safety issues must be thoroughly evaluated to obtain clinical approval to use an exogenous agent, which is a lengthy and expensive process. ¹⁰⁹ Current clinical studies with exogenous CEST agents have been limited to molecules that are already approved for clinical use.

Exogenous CEST agents pose unique challenges for MRI acquisition and analysis. Small molecule agents often have rapid uptake and clearance in pathologic and normal

tissues, typically providing only an ~30-minute window after administration to detect the agent. 110 Furthermore, the concentration of the agent changes throughout this ~30minute detection window. Therefore, very fast CEST MRI methods are critical for rapidly measuring the exogenous CEST agent within in vivo tissue at static or negligibly varying concentration, so that the CEST properties of the agent can be accurately quantified. With regard to analysis, spectral features in the CEST spectrum of an exogenous agent can more easily be fit with Lorentzian line shapes when the MR frequency of the CEST agent does not overlap with other CEST signals or the direct saturation of water. 46,50 Avoiding CEST signal overlap also allows higher saturation powers to be used during the CEST study, which also more rapidly saturates the exogenous agent. Rapid saturation relative to T₂ relaxation time subsequently improves Lorentzian line shape fitting because CEST spectral features are approximately Lorentzian in shape based on the assumption that saturation has reached steady state. 46,51

Most important, CEST MRI is a relatively insensitive molecular imaging technique, requiring a minimum ~10 mM agent concentration within the in vivo tissue for adequate detection. The minimum concentration threshold for detecting an exogenous agent may be higher than for endogenous biomolecules, because the need for fast imaging methods often precludes signal averaging that can improve signal-to-noise ratio (SNR). Furthermore, calculating the difference between images acquired before and after injection combines noise from both images, inherently decreasing contrast-to-noise ratio (CNR) by $\sqrt{2}$. This level of CEST sensitivity has limited the detection of exogenous CEST agents to the kidney and well-vascularized solid tumors. CEST agents have been administered to patients in high amounts of 0.5-4.4 mmol/kg to provide adequate CEST MRI signals for in vivo detection. 111,112 For comparison, clinically approved Gd(III)-based T₁ MRI contrast agents have better detection sensitivity than CEST agents, and are administered to patients at lower 0.1 mmol/kg.

GlucoCEST MRI of Cancer

D-glucose generates a broad CEST effect between 0.8 and 2.2 ppm from the five hydroxyl groups of this sugar (a range of 1–5 ppm and a single frequency of 1.2 ppm have also been used to detect CEST from glucose, at magnetic field strengths of 3T to 11.7T). $^{111,113-115}$ Dynamic glucoC-EST MRI can be used to temporally track the CEST signal to monitor exogenous glucose uptake and washout in tissues by intravenously administering an injection of 0.5–1.7 mmol/kg of glucose in patients, followed by the acquisition of a series of dynamically acquired CEST MR images acquired with 1.6–2 μ T saturation power (Fig. 11). The proximity of the MR frequencies of the CEST signal of glucose and water, especially at 3T magnetic field strength,

requires careful analysis of B_0 inhomogeneity to improve MTR $_{asym}$ measurements with glucoCEST MRI.

Clinical glucoCEST MRI has shown strong enhancement in glioma vs. normal brain tissue, which was comparable to dynamic contrast enhancement (DCE) MRI studies with a gadolinium-based contrast agent. GlucoCEST MRI also demonstrated increased signal in head and neck tumors and a general (but not exact) correlation with Ffluorodeoxyglucose (18FDG) uptake by PET. This study of head and neck cancer demonstrated the need to reduce or compensate for patient motion (ie, from swallowing motion) to obtain adequate CEST MRI datasets before and after injection of the exogenous agent.

In practice, glucoCEST MRI contrast likely arises from a mixture of the extracellular and intracellular hydroxyl groups of glucose and its metabolic products, so that glucoCEST MRI reports on a combination of tumor metabolism and perfusion. 113 Initial glucoCEST MRI studies were assumed to track cell-internalized glucose in tumors, because ¹⁸FDG is rapidly transported into cells within glucose-avid tumor tissues. ¹¹⁴ However, a high \sim 15 mM concentration of blood glucose level has been used to generate glucoCEST MRI detection in tumors, 115 while the 100 nmol/kg injection of ¹⁸FDG for PET detection in tumors is negligible relative to the standard blood glucose level of 4-8 mM. Only a small fraction of glucose is expected to be intracellular during the CEST MRI saturation pulse period, and the intracellular glucose is rapidly metabolized. Therefore, the majority of glucoCEST MRI signal may arise from extracellular glucose in tumor tissue, which effectively acts as a nonspecific tracer agent that reports on the higher vascular perfusion of tumors, similar to other small molecule MRI contrast agents that are approved for clinical use. The general yet inexact correlation between glucoCEST MRI and ¹⁸FDG PET supports this interpretation.

Other sugars have been tested as exogenous CEST MRI contrast agents that may mitigate the disappearance of in vivo glucoCEST MRI signals 30 minutes after administration. Nonradioactive ¹⁹FDG and 2-deoxyglucose generate dynamic CEST signals at 0.5-2 ppm that can be detected in tumor tissues for more than 30 minutes after administration, presumably because these sugars accumulate in cells and are not metabolized during the MRI scan session. 116 However, these derivatives of glucose are potentially toxic at high concentrations, and are therefore limited to studies of small animal models of human cancers. More recently, 3-Omethyl-glucose, glucosamine, and N-acetyl glucosamine have shown similar dynamic CEST MRI detection for longer than 30 minutes, and have shown good in vivo tolerability during small animal studies, providing promise for clinical translation as a more durable exogenous CEST agent for tumor imaging. 117,118 Furthermore, these new agents

have been administered orally during small animal studies, providing hope that patients can simply drink a solution of sugar prior to a CEST MRI scan, which could increase patient acceptance and comfort.

CT Agents That Measure Tumor pH With CEST MRI

Exogenous agents for computed tomography (CT) are approved to be clinically administered intravenously at high 972 mM concentrations and volumes as large as 200 mL. 119 These small-molecule agents are hydrophilic and remain in the extracellular environment, which avoids potential intracellular toxicities. The chemical structures of these CT agents often have an amide group that is adjacent to an aromatic ring (known as an aryl amide), which causes the amide proton to have a unique MR frequency that does not overlap with endogenous biomolecules. The unique MR frequency greatly facilitates selective detection of the CT agent during in vivo CEST MRI studies. Some CT agents carry two unique aryl amides, and can produce CEST signals at two unique MR frequencies of 4.2 and 5.6 ppm. 120 The chemical exchange rate of an amide proton is base-catalyzed, and the CEST signal amplitude of each aryl amide has a different dependency on pH, so that the ratio of these two CEST signals from a CT agent can be used to measure pH. 121,122 Iopromide (Ultravist) has shown the best precision for measuring pH, although iopamidol (Isovue) is generally preferred due to its superior detection sensitivity. 123 A ratio of the CEST signals from a single agent is inherently independent of concentration, and a CEST signal ratio has also been shown to be independent of the endogenous T₁ relaxation time and B₁ inhomogeneity, and largely independent of fluctuations in the physiological temperature range, which improves the accuracy of pH measurements. 124

Iopamidol has been employed to measure extracellular pH and assess tumor acidosis, and thus this method has been termed acidoCEST MRI. 125 Studies with small animal models of solid tumors have shown that acidoCEST MRI results are correlated with tumor growth rate, upregulation of biomarkers associated with aerobic glycolysis and acid transport, and decreased metabolism in rapid response to treatment. 126 More recently, acidoCEST MRI has been translated to the clinic at 3T magnetic field strength and low 1.5 µT saturation power, and has successfully measured the extracellular pH in kidney and metastatic ovarian tumors (Fig. 12). 112,127 Despite this success, these studies have also shown that tumors must have high vascularity to generate high uptake of the agent for adequate CEST MRI detection. Further clinical studies are needed to evaluate pretest measurements of vascularity, or to determine the types of solid tumors that may be reliably interrogated with acidoCEST MRI.

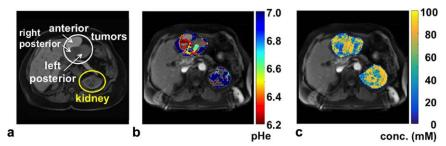

FIGURE 12: AcidoCEST MRI of cancer. a: An anatomical image of a 69-year-old patient with a high-grade serous carcinoma showed the location of three tumors that were metastases from a prior ovarian tumor. b: The parametric map of extracellular pH showed regions of the tumors that were acidic. c: The parametric map of agent concentration showed a range from 56–84 mM in the tumors and 69–80 mM in the kidney. AcidoCEST MR images were acquired with saturation applied between 3.0 and 6.9 ppm with 1.5 μT power for 2 sec, using a 3T MRI scanner. 120 mL of 976 mM iopamidol (Isovue) was administered to the patient. Images were analyzed with the Bloch–McConnell equations. Adapted with permission from Ref. 112.

For comparison, paramagnetic CEST (paraCEST) agents have not yet been translated to the radiology clinic due to this same requirement of high agent uptake for adequate CEST MRI detection. Most of these paraCEST agents incorporate lanthanide ions that are potentially toxic, 128 limiting intravenous administration to concentrations below their CEST detection limit within in vivo tissues. 129 Some paraCEST agents incorporate nontoxic metals, but their oxidation state for CEST MRI are relatively unstable, which may compromise their practical utility. 130 Yet many of the 42 paraCEST agents that have been reported have shown good utility for molecular imaging studies of small animal models. 131,132

Future Diamagnetic CEST Agents

Building on the success of aryl amide-based CT agents, a new class of CEST agents has been developed that incorporate a carboxylic acid and hydroxyl group on an aromatic ring, known as an aryl acid. 133,134 An intramolecular hydrogen bond that involves the proton of the hydroxyl group causes this proton to have a very high MR frequency of 8.5-12 ppm and an unusually slow chemical exchange rate of 220-7100 Hz that are appropriate for generating detectable CEST. Anthranylic acids¹³⁵ and imidazoles¹³⁶ have also shown similar 300-2000 Hz chemical exchange rates and high 4.0-9.3 ppm MR frequencies that can generate unique CEST signals. Similar to aryl amide CT agents, these agents can have CEST signals that are pH-dependent, and thus can be designed to measure extracellular pH. 136 Derivatives of these agents can undergo enzyme-catalyzed modification of a ligand, so that the comparison of enzyme-responsive and unresponsive CEST signals of the agent can then robustly detect enzyme catalysis, which is known as catalyCEST MRI. 137,138 Some drugs have been shown to generate similar CEST effects, providing potential to directly detect drug delivery with theranostic CEST MRI. 139 Although the toxicity of these agents must be thoroughly evaluated to gain approval for clinical use, 140 high concentrations of these agents have been administered to small animal models of human cancers without acute effects, ¹⁴¹ hinting that these agents may be safe. These new diamagnetic CEST agents show the versatility offered by CEST MRI for molecular imaging.

Conclusion

CEST MRI provides new opportunities for clinical molecular imaging. Basic protocols that use a selective saturation pulse followed by a rapid acquisition method are now established in clinical radiology centers, which can provide semiquantitative MTR_{asym} measurements of CEST contrast. Faster MRI acquisition methods and advanced analytic methods continue to be developed to improve this imaging technique. Useful CEST MRI contrast for clinical imaging can be generated from amide, amine, and hydroxyl protons of mobile proteins and peptides, GAG, and glutamate, and from changes in creatine and lactate concentrations. Glucose and iopamidol are exogenous CEST agents that have been administered to patients, and additional diamagnetic CEST agents are under development for clinical translation. Initial clinical CEST MRI studies have shown promising practical utility for evaluating cerebrovascular stroke, cancer, osteoarthritis, muscle physiology, lymphedema, multiple sclerosis, and other neurological disorders.

Acknowledgments

Contract grant sponsor: National Institutes of Health (NIH); contract grant numbers: R01CA167183; R01CA169774; R01CA197029; P50 CA95060; T32HL007955; T32HL066988

The authors thank Drs. Phillip Kuo, Julio Cárdenas-Rodríguez, and Edward Randtke of the Department of Medical Imaging at the University of Arizona for helpful discussions.

References

 Ward KM, Aletras AH, Balaban RS. A new class of contrast agents for MRI based on proton chemical exchange dependent saturation transfer (CEST). J Magn Reson 2000;143:79–87.

Journal of Magnetic Resonance Imaging

- van Zijl PCM, Yadav NN. Chemical exchange saturation transfer (CEST): what is in a name and what isn't? Magn Reson Med 2011;65: 927–948.
- Wada T, Togao O, Tokunaga C, Funatsu R, Kobayashi K, Nakamura Y. Effect of the saturation pulse duration on chemical exchange saturation transfer in amide proton transfer MR imaging: a phantom study. Radiol Phys Technol 2016;9:15–21.
- Zhou J, Wilson DA, Sun PZ, Klaus JA, van Zijl PCM. Quantitative description of proton exchange processes between water and endogenous and exogenous agents for WEX, CEST, and APT experiments. Magn Reson Med 2004;51:945–952.
- Bryant RG. The dynamics of water-protein interactions. Annu Rev Biophys Biomol Struct 1996;25:29–53.
- Morrison C, Stanisz G, Henkelman RM. Modeling magnetization transfer for biological-like systems using a semi-solid pool with a super-Lorentzian line shape and dipolar reservoir. J Magn Reson Series B 1995;108:103–113.
- Li AX, Hudson RHE, Barrett JW, Jones CK, Pasternak SH, Bartha R. Four-pool modeling of proton exchange processes in biological systems in the presence of MRI-paramagnetic chemical exchange saturation transfer (PARACEST) agents. Magn Reson Med 2008;60:1197–1206.
- Zaiss M, Windschuh J, Paech D, et al. Relaxation-compensated CEST MRI of the human brain at 7 T: Unbiased insight into NOE and amide signal changes in human glioblastoma. Neuroimage 2015;112:180– 188.
- Scheidegger R, Wong ET, Alsop DC. Contributors to contrast between glioma and brain tissue in chemical exchange saturation transfer sensitive imaging at 3 Tesla. Neuroimage 2014;99:256–268.
- Pekar J, Jezzard P, Roberts DA, Leigh JS, Frank JA, McLaughlin AC. Perfusion imaging with compensation for asymmetric magnetization transfer effects. Magn Reson Med 1996;35:70–79.
- Hua J, Jones CK, Blakeley J, Smith SA, van Zijl PCM, Zhou J. Quantitative description of the asymmetry in magnetization transfer effects around the water resonance in the human brain. Magn Reson Med 2007;58:786–793.
- Xiao G, Sun PZ, Wu R. Fast simulation and optimization of pulse-train chemical exchange saturation transfer (CEST) imaging. Phys Med Biol 2015;60:4719–4730.
- Sun PZ, Wang E, Cheung JS, Zhang X, Benner T, Sorensen AG. Simulation and optimization of pulsed radio frequency irradiation scheme for chemical exchange saturation transfer (CEST) MRI-demonstration of pH-weighted pulsed-amide proton CEST MRI in an animal model of acute cerebral ischemia. Magn Reson Med 2011;66:1042–1048.
- Schreiner MM, Zbyn S, Schmitt B, et al. Reproducibility and regional variations of an improved gagCEST protocol for the in vivo evaluation of knee cartilage at 7 T. Magn Reson Mat Phys Biol Med 2016;29: 513–521.
- Yoshimaru ES, Randtke EA, Pagel MD, Cárdenas-Rodríguez J. Design and optimization of pulsed chemical exchange saturation transfer MRI using a multiobjective genetic algorithm. J Magn Reson 2016;263: 184–192.
- Liu G, Ali MM, Yoo B, Griswold MA, Tkach JA, Pagel MD. PARACEST MRI with improved temporal resolution. Magn Reson Med 2009;61: 399–408.
- Sun PZ, Cheung JS, Wang E, Benner T, Sorensen AG. Fast multislice pH-weighted chemical exchange saturation transfer (CEST) MRI with unevenly segmented RF irradiation. Magn Reson Med 2011;65:588– 594
- Singh A, Cai K, Haris M, Hariharan H, Reddy R. On B1 inhomogeneoty correction of in vivo human brain glutamate chemical exchange saturation transfer contrast at 7T. Magn Reson Imaging 2013;69:818– 824
- Tee YK, Donahue MJ, Harston GW, Payne SJ, Chappell MA. Quantification of amide proton transfer effect pre- and post-gadolinium contrast agent administration. J Magn Reson Imaging 2014;40:832–838.

- Dai Z, Ji J, Xiao G, et al. Magnetization transfer prepared gradient echo MRI for CESTimaging. PLoS One 2014;9:e112219/1-e112219/7.
- Jiang W, Zhou IY, Wen L, Zhou X, Sun PZ. A theoretical analysis of chemical exchange saturation transfer echo planar imaging (CEST-EPI) steady state solution and the CEST sensitivity efficiency-based optimization approach. Contrast Media Mol Imaging 2016;11:415–423.
- Deng M, Chen SZ, Yuan J, Chan Q, Zhou J, Wang YX. Chemical exchange saturation transfer (CEST) MR technique for liver imaging at 3.0 Tesla: an evaluation of different offset number and an after-meal and over-night-fast comparison. Mol Imaging Biol 2016;18:274–282.
- Schmitt B, Zamecnik P, Zaiss M, et al. A new contrast in MR mammography by means of chemical exchange saturation transfer (CEST) imaging at 3 Tesla: preliminary results. RoFo 2011;183:1030– 1036
- Kim J, Johnson CP, Wang D, Sun PZ. Accelerated CEST MRI using parallel imaging acquisition of golden-angle radial ordering scheme and compressed sensing reconstruction. In: Proc 23rd Annual Meeting ISMRM, Toronto; 2015. p 3621.
- 25. Wu B, Li R, Lin CH, Lin M, Zhou Z. Rapid 3D spiral CEST. In: Proc 24th Annual Meeting ISMRM, Singapore; 2016. p 1517.
- Varma G, Lenkinski RE, Vingradov E. Keyhole chemical exchange saturation transfer. Magn Reson Med 2012;68:1228–1233.
- Heo HY, Zhang Y, Lee DH, Jiang S, Zhao X, Zhou J. Accelerating chemical exchange saturation transfer (CEST) MRI by combining compressed sensing and sensitivity encoding techniques. Magn Reson Med 2016;77:779–788.
- Geades N, Gowland P, Mougin O. CEST analysis via MR fingerprinting. In: Proc 23rd Annual Meeting ISMRM, Toronto; 2015. p 780.
- Xu X, Lee JS, Jerschow A. Ultrafast scanning of exchangeable sites by NMR spectroscopy. Angew Chem Int Ed 2013;52:8281–8284.
- Liu Z, Dimitrov IE, Lenkinski RE, Hajibeigi A, Vinogradov E. UCEPR: Ultrafast localized CEST-spectroscopy with PRESS in phantoms and in vivo. Magn Reson Med 2016;75:1875–1885.
- Vinogradov E, Zhang S, Lubag A, Balschi JA, Sherry AD, Lenkinski RE.
 On resonance low B1 pulses for imaging of the effects of PARACEST agents. J Magn Reson 2005;176:54–63.
- Randtke EA, Pagel MD, Cárdenas-Rodríguez J. QUESPOWR MRI: Quantification of exchange as a function of saturation power on the water resonance. J Magn Reson 2016;270:56–70.
- Xu J, Chan KWY, Xu X, Yadav N, Liu G, van Zijl PCM. On-resonance variable delay multipulse scheme for imaging of fast-exchanging protons and semisolid macromolecules. Magn Reson Med 2017;77:730– 739.
- Scheidegger R, Vinogradov E, Alsop DC. Amide proton transfer imaging with improved robustness to magnetic field inhomogeneity and magnetization transfer asymmetry using saturation with frequency alternating RF irradiation. Magn Reson Med 2011;66:1275–1285.
- Jiadi X, Yadav NN, Bar-Shir A, et al. Variable delay multi-pulse train for fast chemical exchange saturation transfer and relayed-nuclear Overhauser enhancement MRI. Magn Reson Med 2014;71:1798–1812.
- Xian X, Yadav NN, Zeng H, et al. Magnetization transfer contrast suppressed amide proton transfer and relayed nuclear Overhauser enhancement chemical exchange saturation transfer of the human brain at 7 T. Magn Reson Med 2016;75:88–96.
- Yadav NN, Jones CA, Hua J, Xu J, van Zijl PCM. Imaging of endogenous exchangeable proton signals in the human brain using frequency labeled exchange transfer imaging. Magn Reson Med 2013;69:966–973.
- Jin T, Autio J, Obata T, Kim SG. Spin-locking vs. chemical exchange saturation transfer MRI for investigating chemical exchange process between water and labile metabolite protons. Magn Reson Med 2011;65:1448–1460.
- Zu Z, Janve VA, Xu J, Does MD, Gore JC, Gochberg DF. A new method for detecting exchanging amide protons using chemical exchange rotation transfer. Magn Reson Med 2013;69:637–647.

- Sun PZ, van Zijl PC, Zhou J. Optimization of the irradiation power in chemical exchange dependent saturation transfer experiments. J Magn Reson 2005;175:193–200.
- Kim M, Gillen J, Landman BA, Zhou J, van Zijl PCM. Water saturation shift referencing (WASSR) for chemical exchange saturation transfer (CEST) experiments. Magn Reson Med 2009;61:1441–1450.
- Sun PZ, Farrar CT, Sorensen AG. Correction for artifacts induced by B(0) and B(1) field inhomogeneities in pH-sensitive chemical exchange saturation transfer (CEST) imaging. Magn Reson Med 2007:58;1207– 1215.
- Yang S, Wu Y. Investigation of the performance of variable-density Zspectrum acquisition scheme in MR chemical exchange saturation transfer effect quantification. Conf Proc IEEE Eng Med Biol Soc 2015; 2015:7929–7932.
- Kim J, Wu Y, Guo Y, Zheng H, Sun PZ. A review of optimization and quantification techniques for chemical exchange saturation transfer MRI toward sensitive in vivo imaging. Contrast Media Mol Imaging 2015:10:163–178.
- Zaiss M, Xu J, Goerke S, et al. Inverse Z-spectrum analysis for spillover-, MT-, and T1-corrected steady-state pulsed CEST MRI application to pH-weighted MRI of acute stroke. NMR Biomed 2014; 27:240–252.
- Woessner DE, Zhang S, Merritt ME, Sherry AD. Numerical solution of the Bloch equations provides insights into the optimum design of PARACEST agents for MRI. Magn Reson Med 2005;53:790–799.
- Tee YK, Harston GW, Blockley N, et al. Comparing different analysis methods for quantifying the MRI amide proton transfer (APT) effect in hyperacute stroke patients. NMR Biomed 2014;9:1019–1029.
- Murase K, Tanki N. Numerical solutions to the time-dependent Bloch equations revisited. Magn Reson Imaging 2011;1:126–131.
- Zaiss M, Zu Z, Xu J et al. A combined analytical solution for chemical exchange saturation transfer and semi-solid magnetization transfer. NMR Biomed 2015;28:217–230.
- Hingorani DV, Randtke EA, Pagel MD. A catalyCEST MRI contrast agent that detects the enzyme-catalyzed creation of a covalent bond. J Am Chem Soc 2013;135:6396–6398.
- Mulkern RV, Williams ML. The general solution to the Bloch equations with constant rf and relaxation terms: application to saturation and slide selection. Med Phys 1993;20:5–13.
- Jones CK, Huang A, Xu J, et al. Nuclear Overhauser (NOE) imaging in the human brain at 7T. Neuroimage 2013;77:114–124.
- Heo HY, Jones CK, Hua J, et al. Whole-brain amide proton transfer (APT) and nuclear Overhauser enhancement (NOE) imaging in glioma patients using low-power steady-state pulsed chemical exchange saturation transfer (CEST) imaging at 7T. J Magn Reson Imaging 2016; 44:41–50.
- Zhou J, Payen JF, Wilson DA, Traystman RJ, van Zijl PC. Using the amide proton signals of intracellular proteins and peptides to detect pH effects in MRI. Nat Med 2003;9:1085–1090.
- Yan K, Fu Z, Yang C, et al. Assessing amide proton transfer (APT) MRI contrast origins in 9 L gliosarcoma in the rat brain using proteomic analysis. Mol Imaging Biol 2015;17:479–487.
- Sun PZ, Cheung JS, Wang E, Lo EH. Association between pHweighted endogenous amide proton chemical exchange saturation transfer MRI and tissue lactic acidosis during acute ischemic stroke. J Cereb Blood Flow Metab 2011;31:1743–1750.
- Harston GW, Tee YK, Blockley N et al. Identifying the ischaemic penumbra using pH-weighted magnetic resonance imaging. Brain 2015; 138:36–42.
- Tietze A, Blicher J, Mikkelsen IK, et al. Assessment of ischemic penumbra in patients with hyperacute stroke using amide proton transfer (APT) chemical exchange saturation transfer (CEST) MRI. NMR Biomed 2014:27:163–174
- 59. Wang M, Hong X, Chang CF, et al. Simultaneous detection and separation of hyperacute intracerebral hemorrhage and cerebral

- ischemia using amide proton transfer MRI. Magn Reson Med 2015;74: 42–50.
- Dula AN, Asche EM, Landman BA, et al. Development of chemical exchange saturation transfer at 7T. Magn Reson Med 2011;66:831– 838.
- Dula AN, Pawate S, Dethrage LM et al. Chemical exchange saturation transfer of the cervical spinal cord at 7 T. NMR Biomed 2016;29: 1249–1257.
- Wells JA, O'Callaghan JM, Holmes HE, et al. In vivo imaging of tau pathology using multi-parametric quantitative MRI. NeuroImage 2015; 111;369–378.
- 63. Donahue MJ, Donahue PCM, Rane S, et al. Assessment of lymphatic impairment and interstitial protein accumulation in patients with breast cancer treatment-related lymphedema using CEST MRI. Magn Reson Med 2016;75:345–355.
- Zhou J, Yan K, Zhu H. A simple model for understanding the origin of the amide proton transfer MRI signal in tissue. Appl Magn Reson 2012;42:393–402.
- Goerke S, Milde KS, Bukowiecki R, et al. Aggregation-induced changes in the chemical exchange saturation transfer (CEST) signals of proteins. NMR Biomed 2016 [Epub ahead of print] DOI: 10.1002/ nbm.3665.
- 66. Warburg O. On the origin of cancer cells. Science 1956;123:309–314.
- Windschuh J, Zaiss M, Meissner JE, et al. Correction of B₁ inhomogeneities relaxation-compensated CEST imaging. NMR Biomed 2015;28: 529–537.
- Zaiss M, Windschuh J, Goerke S, et al. Downfield-NOE-suppressed amide-CEST MRI at 7 Tesla provides a unique contrast in human glioblastoma. Magn Reson Med 2017;77:196–208.
- Wen Z, Hu S, Huang F, et al. MR imaging of high-grade brain tumors using endogenous protein and peptide-based contrast. NeuroImage 2010;51:616–622.
- Zhao X, Wen Z, Huang F, et al. Saturation power dependence of amide proton transfer image contrasts in human brain tumors and strokes at 3 T. Magn Reson Med 2011;66:1033–1041.
- Jones CK, Schlosser MJ, van Zijl PC, Pomper MG, Golay X, Zhou J. Amide proton transfer imaging of human brain tumors at 3T. Magn Reson Med 2006;56:585–592.
- Zhou J, Blakeley JO, Hua J, et al. Practical data acquisition method for human brain tumor amide proton transfer (APT) imaging. Magn Reson Med 2008;60:842–849.
- Zhou J, Zhu H, Lim M, et al. Three-dimensional amide proton transfer MR imaging of gliomas: initial experience and comparison with gadolinium enhancement. J Magn Reson Imaging 2013;38:1119–1128.
- Togao O, Yoshiura T, Keupp J, et al. Amide proton transfer imaging of adult diffuse gliomas: correlation with histopathological grades. Neuro-Oncology 2014;16:441–448.
- Blakeley JO, Ye X, Lim M, et al. The role of amide proton transfer imaging in detecting active malignant glioma. J Clin Oncol 2011;29: 2024.
- Zhou J, Tryggestad E, Wen Z, et al. Differentiation between glioma and radiation necrosis using molecular magnetic resonance imaging of endogenous proteins and peptides. Nat Med 2011;17:130–134.
- Park KJ, Kim HS, Park JE, et al. Added value of amide proton transfer imaging to conventional and perfusion MR imaging for evaluating the treatment response of newly diagnosed glioblastoma. Eur Radiol 2016;26:4390–4403.
- Ma B, Blakeley JO, Hong X, et al. Applying amide proton transferweighted MRI to distinguish pseudoprogression from true progression in malignant gliomas. J Magn Reson Imaging 2016;44:456–462.
- Gerigk L, Schmitt B, Stieltjes B, et al. 7 Tesla imaging of cerebral radiation necrosis after arteriovenous malformations treatment using amide proton transfer (APT) imaging. J Magn Reson Imaging 2012; 35:1207–1209.

Journal of Magnetic Resonance Imaging

- Wansapura JP, Holland SK, Dunn RS, Ball WS. NMR relaxation times in the human brain at 3.0 Tesla. J Magn Reson Imaging 1999;9:531– 538
- Harris RJ, Cloughesy TF, Liau LM, et al. pH-weighted molecular imaging of gliomas using amine chemical exchange saturation transfer MRI. Neurooncology 2015;17:1514–1524.
- McVicar N, Li AX, Goncalves DF, et al. Quantitative tissue pH measurement during cerebral ischemia using amine and amide concentration-independent detection (AACID) with MRI. J Cereb Blood Flow Metab 2014;34:690–698.
- 83. Marathe K, McVicar N, Li A, Bellyou M, Meakin S, Bartha R. Topiramate induces acute intracellular acidification in glioblastoma. J Neurooncol 2016;130:465–472.
- Harris RJ, Cloughesy TF, Liau LM, et al. Simulation, phantom validation, and clinical evaluation of fast pH-weighted molecular imaging using amine chemical exchange saturation transfer echo planar imaging (CEST-EPI) in glioma at 3 T. NMR Biomed 2016;29:1563– 1576.
- Ling W, Regatte RR, Navon G, Jerschow A. Assessment of glycosaminoglycan concentration in vivo by chemical exchange-dependent saturation transfer (gagCEST). Proc Natl Acad Sci U S A 2008;105:2266– 2270.
- Zhou J, van Zijl PCM. Chemical exchange saturation transfer imaging and spectroscopy. Prog NMR Spectrosc 2006;48:109–136.
- Hills BP, Cano C, Belton PS. Proton NMR relaxation studies of aqueous polysaccharide systems. Macromolecules 1991;24:2944–2950.
- Singh A, Haris M, Cai K, et al. Chemical exchange saturation transfer magnetic resonance imaging of human knee cartilage at 3 T and 7 T. Magn Reson Med 2012;68:588–594.
- Lee YH, Yang J, Jeong HK, Suh JS. Assessment of the patellofemoral cartilage: Correlation of knee pain score with magnetic resonance cartilage grading and magnetization transfer ratio asymmetry of glycosaminoglycan chemical exchange saturation transfer. Magn Reson Imaging 2016;35:61–68.
- 90. Schmitt B, Zbyn S, Steizeneder D, et al. Cartilage quality assessment by using glycosaminoglycan chemical exchange saturation transfer and (23)Na MR imaging at 7T. Radiology 2011;260:257–264.
- Rehnitz C, Kupfer J, Streich NA, et al. Comparison of biochemical cartilage imaging techniques at 3 T MRI. Osteo Cartil 2014;22:1732– 1742.
- Schleich C, Muller-Lutz A, Zimmermann L, et al. Biochemical imaging of cervical intervertebral discs with glycosaminoglycan chemical exchange saturation transfer magnetic resonance imaging: feasibility and initial results. Skeletal Radiol 2016;45:79–85.
- 93. Kim M, Chan Q, Anthony MP, Cheung KMC, Samartzis D, Khong PL. Assessment of glycosaminoglycan distribution in human lumbar intervertebral discs using chemical exchange saturation transfer at 3 T: feasibility and initial experience. NMR Biomed 2011;24:1137–1144.
- Schleich C, Muller-Lutz A, Eichner M, et al. Glycosaminoglycan chemical exchange saturation transfer of lumbar intervertebral discs in healthy volunteers. Spine 2016;41:146–152.
- Schleich C, Muller-Lutz A, Matuschke F, et al. Glycosaminoglycan chemical exchange saturation transfer of lumbar intervertebral discs in patients with spondyloarthritis. J Magn Reson Imaging 2015;42:1057– 1063.
- Schleich C, Muller-Lutz A, Blum K, et al. Facet tropism and facet joint orientation: risk factors for the development of early biochemical alterations of lumbar intervertebral discs. Osteo Cartil 2016;10:1761– 1768
- Wada T, Togao O, Tokunaga C, et al. Glycosaminoglycan chemical exchange saturation transfer in human lumbar intervertebral discs: Effect of saturation pulse and relationship with low back pain. J Magn Reson Imaging 2017;45:863–871.
- 98. Mueller-Lutz A, Schleich C, Schmitt B, et al. Gender, BMI and T2 dependencies of glycosaminoglycan chemical exchange saturation transfer in intervertebral discs. Magn Reson Imaging 2016;34:271–275.

- Krishnamoorthy G, Nanga RP, Bagga P, Hariharan H, Reddy R. High quality three-dimensional gagCEST imaging of in vivo human knee cartilage at 7 Tesla. Magn Reson Med 2017;77:1866–1873.
- Cai K, Haris M, Singh A, et al. Magnetic resonance imaging of glutamate. Nat Med 2012;18:302–306.
- Cai K, Singh A, Roalf DR, et al. Mapping glutamate in subcortical brain structures using high-resolution GluCEST MRI. NMR Biomed 2013;26:1278–1284.
- Davis KA, Nanga RP, Das S, et al. Glutamate imaging (GluCEST) lateralizes epileptic foci in nonlesional temporal lobe epilepsy. Sci Transl Med 2015;7:309ra161.
- Kogan F, Sigh A, Debrosse C, et al. Imaging of glutamate in the spinal cord using GluCEST. NeuroImage 2013;77:262–267.
- Kogan F, Haris M, Singh A, et al. Method for high-resolution imaging of creatine in vivo using chemical exchange saturation transfer. Magn Reson Med 2014;71:164–172.
- Kogan F, Haris M, Debrosse C, et al. In vivo chemical exchange saturation transfer of creatine (CrCEST) in skeletal muscle at 3 T. J Magn Reson Imaging 2014;40:596–602.
- 106. Rerich E, Zaiss M, Korzowski A, Ladd ME, Bachert P. Relaxation-compensated CEST-MRI at 7 T for mapping of creatine content and pH preliminary application in human muscle tissue in vivo. NMR Biomed 2015:28;1402–1412.
- DeBrosse C, Prakash R, Nanga R, et al. Lactate chemical exchange saturation transfer (LATEST) Imaging in vivo: A biomarker for LDH activity. Sci Rep 2016;6:19517.
- Kogan F, Stafford RB, Englund EK, et al. Perfusion has no effect on the in vivo CEST effect from Cr(CrCEST) in skeletal muscle. NMR Biomed 2017 [Epub ahead of print] DOI 10.1002/nbm.3673.
- Agdeppa ED, Spilker ME. A review of imaging agent development. AAPS J 2009;11:286–299.
- 110. Barnes SL, Whisenant JG, Loveless ME, Yankeelov TE. Practical dynamic contrast enhanced MRI in small animal models of cancer: Data acquisition, data analysis, and interpretation. Pharmaceutics 2012;4:442–478.
- Wang J, Weygand J, Hwang K, et al. Magnetic resonance imaging of glucose uptake and metabolism in patients with head and neck cancer. Sci Rep 2016;6:30618.
- Jones KM, Randtke EA, Yoshimaru E, et al. Clinical translation of acidosis measurements with acidoCEST MRI. Mol Biol Imaging 2016 [Epub ahead of print] DOI:10.1007/s11307-016-1029-7.
- Chan KW, McMahon MT, Kato Y, et al. Natural D-glucose as a biodegradable MRI contrast agent for detecting cancer. Magn Reson Med 2012;68:1764–1773.
- Walker-Samuel S, Ramasawmy R, Torrealdea F, et al. In vivo imaging of glucose uptake and metabolism in tumors. Nat Med 2013;19: 1067–1072.
- 115. Xu X, Yadav NN, Knutsson L, et al. Dynamic glucose-enhanced (DGE) MRI: Translation to human scanning and first results in glioma patients. Tomography 2015;1:105–114.
- Rivlin M, Horey J, Tsarfaty I, Navon G. Molecular imaging of tumors and metastases using chemical exchange saturation transfer (CEST) MRI. Sci Rep 2013;3:3045.
- Rivlin M, Tsarfaty I, Navon G. Functional molecular imaging of tumors by chemical exchange saturation transfer MRI of 3-O-methyl-D-glucose. Magn Reson Med 2014;72:1375–1380.
- Riflin M, Navon G. Glucosamine and N-acetyl glucosamine as new CEST MRI agents for molecular imaging of tumors. Sci Rep 2016;6: 32648.
- Valentini AL, Tartaglione T, Monti L, Marano P. Iomeprol versus iopamidol in contrast-enhanced computed tomography of thoracic and abdominal organs. Eur J Radiol 1994;18(Suppl 1):S88–92.
- Longo D, Colombo S, Dastru W, et al. Evaluating iopamidol as pHresponsive CEST agent at 3 and 7 T. Contrast Media Mol Imaging 2009;4:294–295.

- Longo DL, Dastru W, Digilio G, et al. lopamidol as a responsive MRI-chemical exchange saturation transfer contrast agent for pH mapping of kidneys: in vivo studies in mice at 7 T. Magn Reson Med 2011:65:202–211.
- 122. Chen LQ, Randtke EA, Jones KM, Moon BF, Howison CM, Pagel MD. Evaluations of tumor acidosis within in vivo tumor models using parametric maps generated with acidoCEST MRI. Mol Imaging Biol 2015;17:488–496.
- Moon BF, Jones KM, Chen LQ, et al. A comparison of iopromide and iopamidol, two acidoCEST MRI contrast media that measure tumor extracellular pH. Contrast Media Mol Imaging 2015;10:446–455.
- Sheth VR, Liu G, Li Y, Pagel MD. Improved pH measurements with a single PARACEST MRI contrast agent. Contrast Media Mol Imaging 2012;7:26–34.
- Chen LQ, Howison CM, Jeffery JJ, Robey IF, Kuo PH, Pagel MD. Evaluations of extracellular pH within in vivo tumors using acidoCEST MRI. Magn Reson Med 2014;72:1408–1417.
- Akhenblit PJ, Hanke NT, Gill A, et al. Assessing metabolic changes in response to mTOR inhibition in a Mantle cell lymphoma xenograft model using acidoCEST MRI. Mol Imaging 2016;15:1–10.
- Muller-Lutz A, Khalil N, Schmitt B, et al. Pilot study of iopamidolbased quantitative pH imaging on a clinical 3 T MR scanner. Magn Reson Mater Phys 2014;27:477–485.
- Kuo PH, Kanal E, Abu-Alfa AK, Cowper SE. Gadolinium-based MR contrast agents and nephrogenic systemic fibrosis. Radiology 2007; 243:647–649.
- Sheth VR, Li Y, Chen LQ, Howison CM, Flask CA, Pagel MD. Measuring in vivo tumor pHe with CEST-FISP MRI. Magn Reson Med 2012; 67:760–768.
- Dorazio SJ, Olatunde AO, Tsitovich PB, Morrow JR. Comparison of divalent transition metal ion paraCEST MRI contrast agents. J Biol Inorg Chem 2014;19:191–205.

- Yoo B, Pagel MD. An overview of responsive MRI contrast agents for molecular imaging. Front Biosci 2008;13:1733–1752.
- Hingorani DV, Bernstein AS, Pagel MD. A review of responsive MRI contrast agents: 2005-2014. Contrast Media Mol Imaging 2015;10: 245-265.
- 133. Yang X, Song X, Li Y, et al. Salicylic acid and analogues as diaCEST MRI contrast agents with highly shifted exchangeable proton frequencies. Angew Chem Int Ed 2013;52:8116–8119.
- Yang X, Yadav NN, Song X, et al. Tuning phenols with intramolecular bond shifted hydrogens (IM-SHY) as diaCESTMRI contrast agents. Chem Eur J 2014;20:15824–15832.
- 135. Song X, Yang X, Ray Banerjee S, Pomper MG, McMahon MT. Anthranilic acid analogs as diamagnetic CEST MRI contrast agents that feature an intramolecular-bond shifted hydrogen. Contrast Media Mol Imaging 2015;10:74–80.
- Yang X, Song X, Ray Banerjee S, et al. Developing imidazoles as CEST MRI pH sensors. Contrast Media Mol Imaging 2016;11:304–312.
- 137. Hingorani DV, Montano LA, Randtke EA, Lee YS, Cardenas-Rodriguez J, Pagel MD. A single diamagnetic catalyCEST MRI contrast agent that detects cathepsin B enzyme activity by using a ratio of two CEST signals. Contrast Media Mol Imaging 2016;11:130–138.
- Sinharay S, Fernández-Cuervo G, Acfalle JP, Pagel MD. Detection of sulfatase enzyme activity with a catalyCEST MRI contrast agent. Chem Eur J 2016;22:6491–6495.
- Li Y, Chen H, Xu J, et al. CEST theranostics: label-free MR imaging of anticancer drugs. Oncotarget 2016;7:6369–6378.
- Li J, Feng X, Zhu W, et al. Chemical exchange saturation transfer (CEST) agents: Quantum chemistry and MRI. Chem Eur J 2016;22: 264–271.
- Sinharay S, Randtke EA, Jones KM, et al. Noninvasive detection of enzyme activity in tumor models of human ovarian cancer using catalyCEST MRI. Magn Reson Med 2017;77:2005–2014.